Valutazione ecografica zona trocanterica

<p>PAZIENTE S.B.43</p> <p>PRIMA DOPO</p>  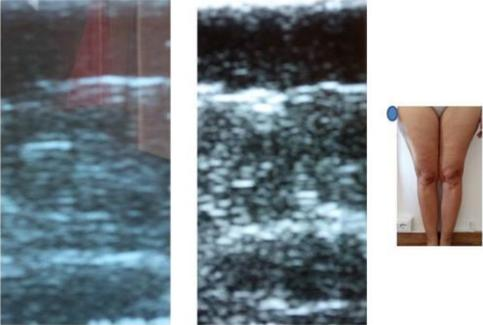 <p>This panel shows the ultrasound evaluation for patient S.B.43. It includes two side-by-side ultrasound images labeled 'PRIMA' and 'DOPO', and a clinical photograph of the patient's legs from the back, with a blue dot on the right trochanteric area.</p>	<p>PAZIENTE C. B. 42</p> <p>PRIMA DOPO</p>  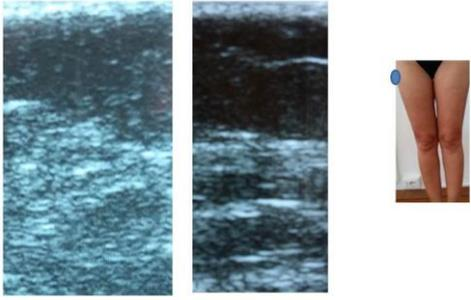 <p>This panel shows the ultrasound evaluation for patient C. B. 42. It includes two side-by-side ultrasound images labeled 'PRIMA' and 'DOPO', and a clinical photograph of the patient's legs from the back, with a blue dot on the right trochanteric area.</p>
<p>PAZIENTE F. M. 56</p> <p>PRIMA DOPO</p>  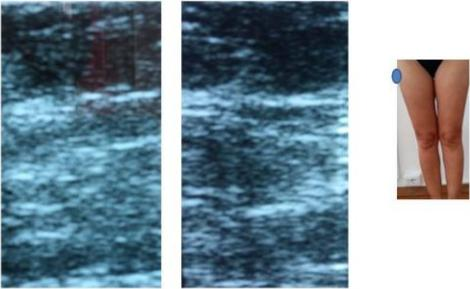 <p>This panel shows the ultrasound evaluation for patient F. M. 56. It includes two side-by-side ultrasound images labeled 'PRIMA' and 'DOPO', and a clinical photograph of the patient's legs from the back, with a blue dot on the right trochanteric area.</p>	<p>PAZIENTE F. D. 29</p> <p>PRIMA DOPO</p>  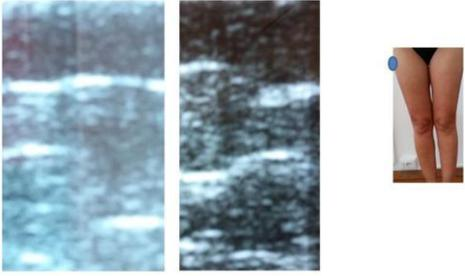 <p>This panel shows the ultrasound evaluation for patient F. D. 29. It includes two side-by-side ultrasound images labeled 'PRIMA' and 'DOPO', and a clinical photograph of the patient's legs from the back, with a blue dot on the right trochanteric area.</p>
<p>PAZIENTE V. R. 33</p> <p>PRIMA DOPO</p>  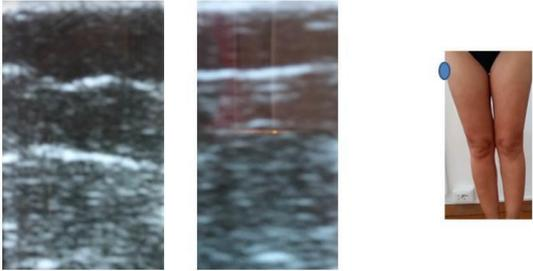 <p>This panel shows the ultrasound evaluation for patient V. R. 33. It includes two side-by-side ultrasound images labeled 'PRIMA' and 'DOPO', and a clinical photograph of the patient's legs from the back, with a blue dot on the right trochanteric area.</p>	<p>PAZIENTE S. G. 19</p> <p>PRIMA DOPO</p>  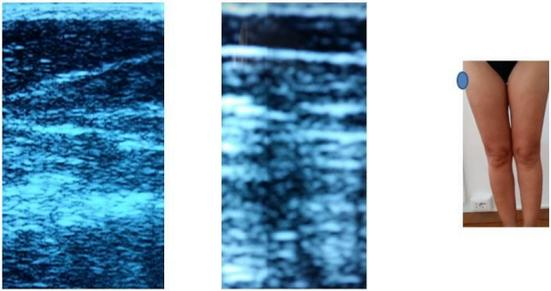 <p>This panel shows the ultrasound evaluation for patient S. G. 19. It includes two side-by-side ultrasound images labeled 'PRIMA' and 'DOPO', and a clinical photograph of the patient's legs from the back, with a blue dot on the right trochanteric area.</p>

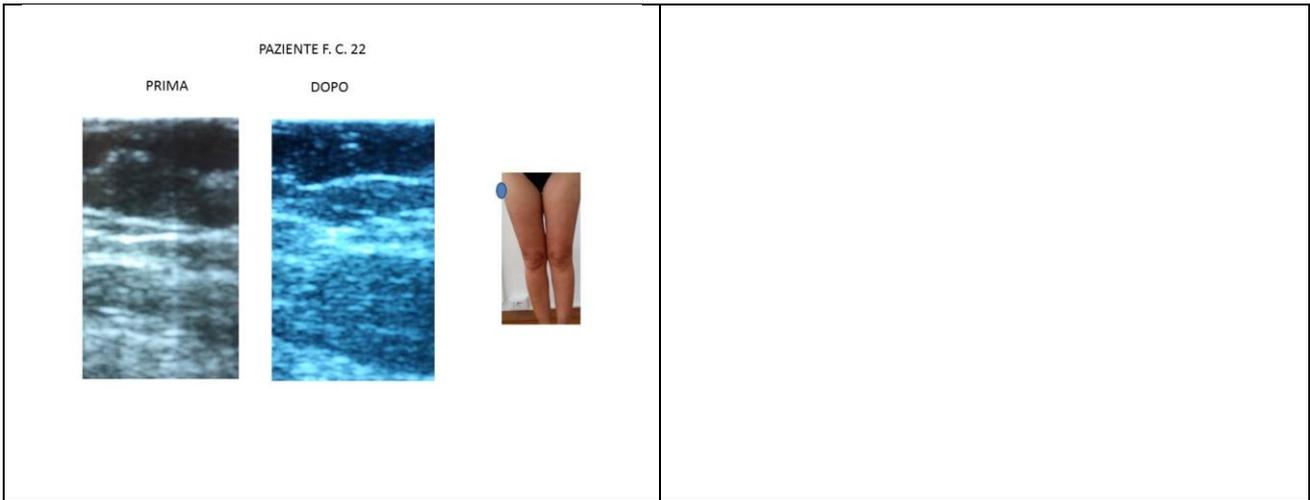

Valutazione ecografica zona ginocchio interno

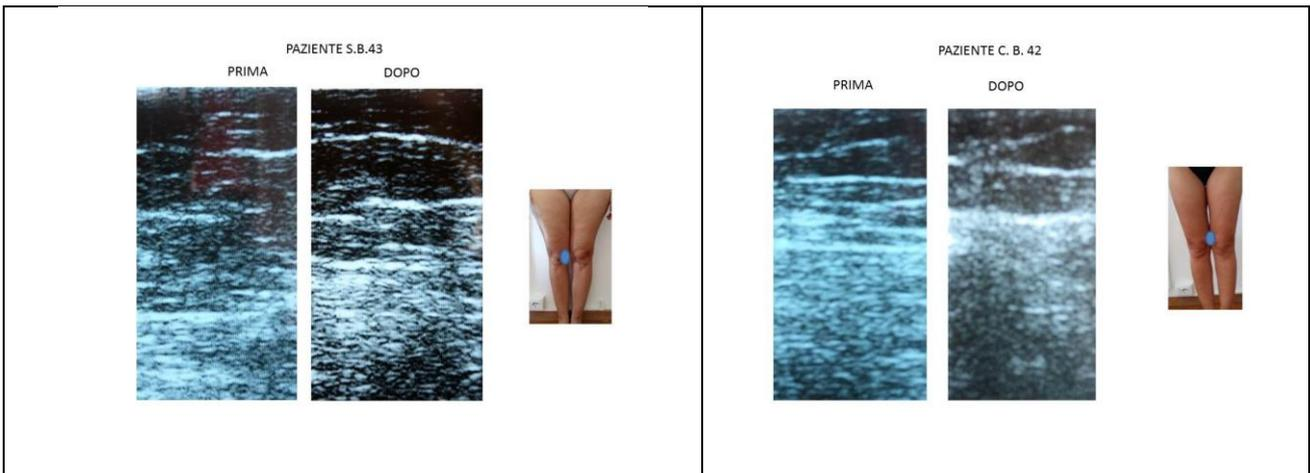

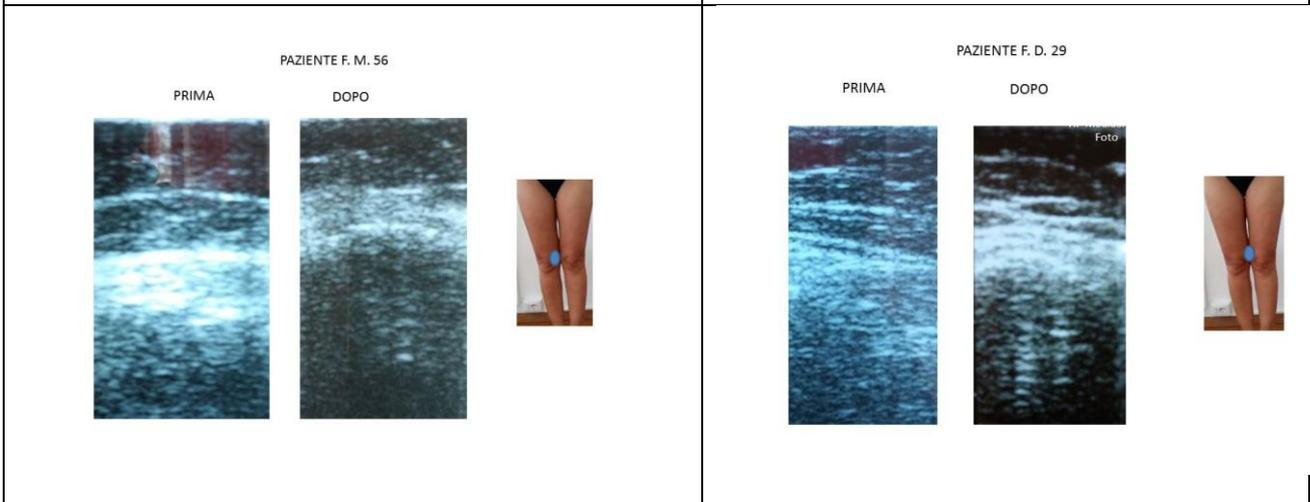

PAZIENTE V. R. 33

PRIMA

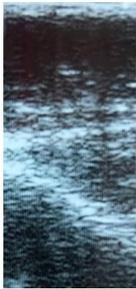

DOPO

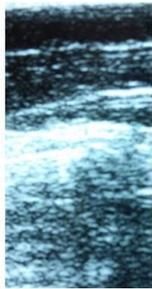

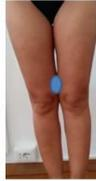

PAZIENTE S. G. 19

PRIMA

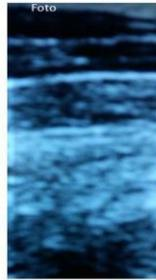

DOPO

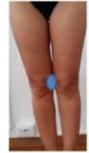

PAZIENTE F. C. 22

PRIMA



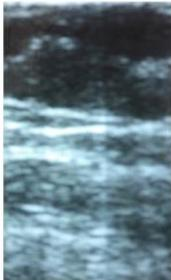

DOPO

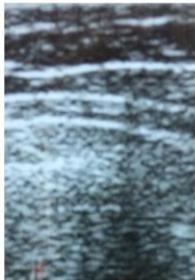

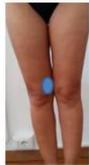

Valutazione ecografica zona malleolo interno

<p>PAZIENTE S.B.43</p> <p>PRIMA DOPO</p>  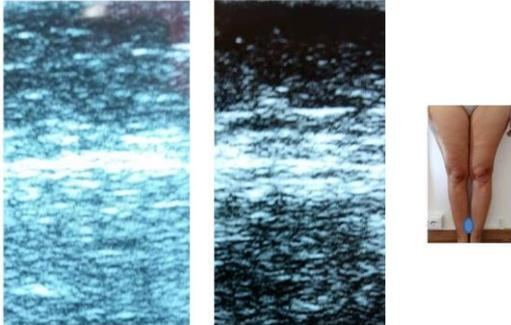 <p>This panel shows the ultrasound evaluation for patient S.B.43. It includes two vertical ultrasound images labeled 'PRIMA' and 'DOPO', and a small clinical photograph of the patient's lower legs with a blue marker on the medial malleolus.</p>	<p>PAZIENTE C. B. 42</p> <p>PRIMA DOPO</p>  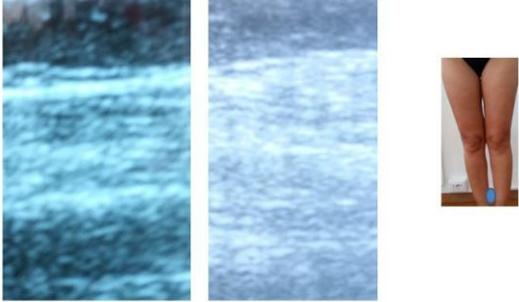 <p>This panel shows the ultrasound evaluation for patient C. B. 42. It includes two vertical ultrasound images labeled 'PRIMA' and 'DOPO', and a small clinical photograph of the patient's lower legs with a blue marker on the medial malleolus.</p>
<p>PAZIENTE F. M. 56</p> <p>PRIMA DOPO</p>  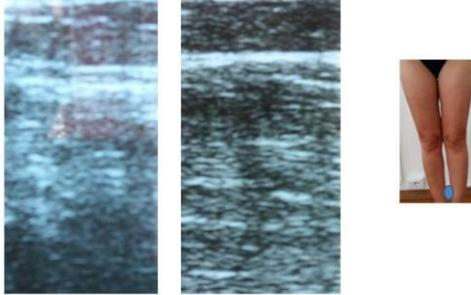 <p>This panel shows the ultrasound evaluation for patient F. M. 56. It includes two vertical ultrasound images labeled 'PRIMA' and 'DOPO', and a small clinical photograph of the patient's lower legs with a blue marker on the medial malleolus.</p>	<p>PAZIENTE F. D. 29</p> <p>PRIMA DOPO</p>   <p>This panel shows the ultrasound evaluation for patient F. D. 29. It includes two vertical ultrasound images labeled 'PRIMA' and 'DOPO', and a small clinical photograph of the patient's lower legs with a blue marker on the medial malleolus.</p>
<p>PAZIENTE V. R. 33</p> <p>PRIMA DOPO</p>  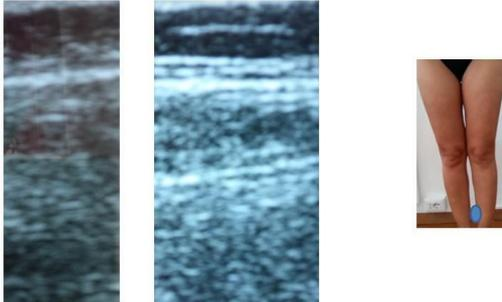 <p>This panel shows the ultrasound evaluation for patient V. R. 33. It includes two vertical ultrasound images labeled 'PRIMA' and 'DOPO', and a small clinical photograph of the patient's lower legs with a blue marker on the medial malleolus.</p>	<p>PAZIENTE S. G. 19</p> <p>PRIMA DOPO</p>   <p>This panel shows the ultrasound evaluation for patient S. G. 19. It includes two vertical ultrasound images labeled 'PRIMA' and 'DOPO', and a small clinical photograph of the patient's lower legs with a blue marker on the medial malleolus.</p>

PAZIENTE F. C. 22

PRIMA



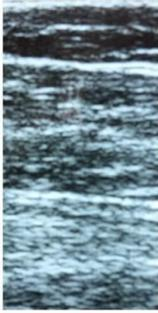

DOPO



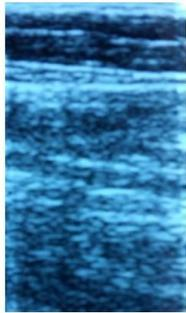

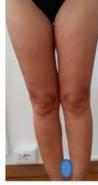

Valutazione Impedenziometrica Distrettuale

Paziente: S.B. 43 PRIMA Acqua extra 6,81 lt	Paziente: S.B. 43 DOPO Acqua extra 6,40 lt
Paziente: C.B. 42 PRIMA Acqua extra 5,83 lt	Paziente: C.B. 42 DOPO Acqua extra 5,80 lt
Paziente: F.M. 56 PRIMA Acqua extra 6,21 lt	Paziente: F.M. 56 DOPO Acqua extra 6,05 lt
Paziente: F.D. 29 PRIMA Acqua extra 5,80 lt	Paziente: F.D. 29 DOPO Acqua extra 5,37 lt
Paziente: V.R. 33 PRIMA Acqua extra 5,75 lt	Paziente: V.R. 33 DOPO Acqua extra 5,61 lt
Paziente: S.G. 19 PRIMA Acqua extra 5,76 lt	Paziente: S.G. 19 DOPO Acqua extra 5,74 lt
Paziente: F.C. 22 PRIMA Acqua extra 5,11 lt	Paziente: F.C. 22 DOPO Acqua extra 5,08 lt